Pathology Section

Evaluation of Fluorescent Staining for Diagnosis of Leprosy and its Impact on Grading of the Disease: Comparison with Conventional Staining

DEEPA SOWKUR ANANDARAMA ADIGA¹, SUREKHA B HIPPARGI², GURURAJA RAO³, DEBARSHI SAHA⁴, BHEEMRAO RAMLING YELIKAR⁵, MAHESH KARIGOUDAR⁶

ABSTRACT

Introduction: Leprosy is a chronic infectious disease caused by *Mycobacterium leprae* (*M. leprae*). Histopathological examination of skin lesion is the gold standard for diagnosis. We evaluated the possible role of fluorescent microscopy in this direction which is increasingly used for rapid screening.

Aim: To compare the efficacy of auramine rhodamine stain with Ziehl-Neelsen and modified Fite-faraco staining in diagnosing M. leprae in tissue sections.

Study Design: Experimental, cross-sectional and retrospective study conducted for 4 years.

Methods and Materials: Skin biopsies of sixty clinically diagnosed leprosy patients were stained by Ziehl-Neelsen, Fite-Faraco and fluorescent stain. The presence of the bacilli and the bacillary index was scored for each case. The bacillary index by each staining methods were compared.

Statistical Analysis: SPSS v 17 (IBM, New York) used for data

analysis. Chi-Square test was used to calculate significance between differences. The p-value of <0.05 was considered as statistically significant. Pearson Correlation (r-value determined) was also used for comparison between groups.

Results: Sensitivity of fluorescent stain for indeterminate and borderline tuberculoid leprosies were 100% each. Positivity rates and mean bacteriological index with fluorescent stain was higher (43.3 and 11.5 respectively) as compared to that of Ziehl- Neelsen and Fite-faraco when the bacillary load was less (bacillary index < 3). There was significant correlation between the three staining types at higher bacillary load. There was a higher mean bacillary index with fluorescent stain as well as detection of an additional multibacillary case.

Conclusion: Fluorescent method is more sensitive than modified fite-faraco method in detecting lepra bacilli in tissue sections especially in cases with bacillary index less than three. With its higher sensitivity, paucibacillary cases could be upgraded to multibacillary thus affecting treatement decisions.

Keywords: Auramine-Rhodamine, Fite-Faraco, Ziehl-Neelsen stain

INTRODUCTION

Leprosy is an age old disease affecting mankind with myriad clinicopathological forms. It is a chronic infectious disease caused by *Mycobacterium leprae* (*M. leprae*). The immune response of the patient and the density of the bacteria in the lesion (Bacterial Index -BI) determine the clinical manifestation and the infectivity of the disease. Accordingly the disease manifests as a spectrum beginning from lesions having low immunity and high infectivity to those having high immunity and low infectivity [1]. This clinicopathological spectrum determines the treatment regimen [2,3].

Although the incidence of leprosy is declining, it continues to prevail in practically every corner of the globe [4]. As far as tropical countries like India are considered, it is still one of the problems of public health importance [4,5]. This problem can be tackled by correct diagnosis and timely treatment. Diagnosis of leprosy is by demonstration of the lepra bacilli in slit skin smears and skin biopsies. Histopathological examination of skin remains the cornerstone in this regard [5,6]. The clinicopathological type is derived by correlation of clinical, histopathological features and the presence of lepra bacilli with assessment of the bacillary index in the lesional biopy. Bacillary index is an important determining factor in the choice of treatment regimen which is based on the clinicopathological type [5]. Ziehl-Neelsen (ZN) staining is the old and conventional method of detection of the organism in clinical specimens [7]. But the sensitivity of this stain is lower than that of Modified Fite-Faraco (FF) technique as far as its utility in tissue sections is considered. Fite-Faraco stain is the routinely used

method to demonstrate *Mycobacterium leprae* in tissue sections [3].

Though FF staining is more sensitive than ZN method in detection of *Mycobacterium leprae* in tissue sections, it is not free from flaws [8,9]. The density of the bacilli should be about 1000 per cubic millimeter of the tissue to pick single bacilli in the section [1]. The laborious search for the bacilli is tiresome leading to observer fatigue and chances of false negativity leads to under diagnosis and possible under grading of the disease. The effect of this on treatment of the patient and in turn on the community need not be over emphasized. Several studies have been done on fluorescent microscopic technique in this direction, particularly on the diagnosis of the disease [8-10]. Most of them were done on slit skin smears and only few on tissue sections [11-14]. However, the impact of fluorescent staining on the bacteriological index and thereby, the clinical grade of the disease has been lacking in the English language literature.

We hereby undertook the study with the aim of comparing the sensitivity of fluorescent microscopy with that of ZN staining and FF technique in detecting *Mycobacterium leprae* in tissue sections as well as the effect on grading of the disease, if any, which may have treatment implications.

MATERIALS AND METHODS

The current study is retrospective one, spanning four years, from July 2006 to June 2010 at Shri BM Patil Medical College, Bijapur

including a total of sixty skin biopsies from patients clinically diagnosed as leprosy. Ethical approval was obtained from the Institutional ethical clearance committee. The disease was classified according to clinical, histopathological and modified Fite-Faraco staining results into Indeterminate (IL), Tuberculoid (IT), Borderline- Tuberculoid (BT), Mid-Borderline (BB), Borderline Lepromatous (BL) and Lepromatous Leprosy (LL) [3]. Skin biopsies received were routinely processed and after embedding in paraffin blocks, 5μ thick sections were cut. One section each were stained with Haematoxylin and Eosin (H&E) stain, FF, ZN and fluorescent stain (FL) using the standard methods.

For fluorescent staining ribbons containing four to five serial sections were taken on clean scratch free slides. No adhesives like egg albumin were used. After deparaffinisation in xylene-peanut oil, the auramine–rhodamine (HiMedia, Mumbai, India) staining was done according to the procedure of Kuper and May [15]. For each batch of sections that were stained, sections from a skin biopsy of a typical lepromatous leprosy patient and a skin biopsy from a normal individual were used as controls.

Determination of Bacteriological Index

The stained tissue sections were observed immediately under the fluorescent microscope. All sections were screened under 10X and 40X objectives. Sections showing organisms with typical morphology of *Mycobacterium leprae* bacilli by the 40X objective were confirmed using 100X objective. Only strongly fluorescing organisms were considered for a definitive diagnosis. Bacillary fragments were not taken into consideration. *Mycobacterium leprae* that appeared as solid bright yellow green fluorescing rod shaped organisms and only when interspersed with the light staining artifacts was considered diagnostic for *Mycobacterium leprae* [Table/Fig-1a,b]. Bacteriological index (BI) [3] was calculated under oil immersion field. According to Ridleys logarithmic scale, it is graded from zero to six +, which is based on the number of bacilli seen on an average microscopic field under 100X objective.

Since, BI is a continuous variable we divided the cases into two groups i.e., those with BI<3 and those with BI>3, for comparison between groups. Considering Fite-Faraco (FF) method to be the standard test, we compared its performance to that of ZN and Fluorescent (FL) methods.

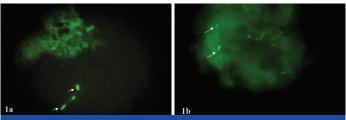

[Table/Fig-1]: (a): A case of indeterminate leprosy showing brightly flourescing lepra bacilli. BI-1+ (arrows). (b): A case of tuberculoid leprosy showing a single fluorescing bacilli not detected by Fite-Faraco. BI- 1+ (arrows) (Auramine- Rhodamine, 40X).

STATISTICAL ANALYSIS

Data was analysed using SPSS v 12 (SPSS Inc. Chicago). Sensitivity, specificity, Positive Predictive Value (PPV) and Negative Predictive Values (NPV) for each tests were calculated. Chi-Square test was used to calculate significance between differences, p-value of < 0.05 was considered as statistically significant. Pearson correlation (r-value determined) was also used for comparison between groups.

RESULTS

Fluorescent stain in Indeterminate Leprosy (IL) cases was significantly more positive than that with ZN or FF stain [Table/ Fig-2].

Histopathological Diagnosis	Total No. of	ZN Stain	Modified Fite- Faraco Stain	Fluorescent Stain	
	Patients	Positivity Rate n (%)	Positivity Rate n (%)	Positivity Rate n (%)	
IL	30	1 (3.3)	1 (3.3)	8 (26.7)	
Π	2	0	0	0	
BT	14	2 (14.3)	4 (28.6)	4 (28.6)	
BB	0	0	0	0	
BL	2	1 (50)	2 (100)	2 (100)	
LL	12	12 (100)	12 (100)	12 (100)	
Total	60	16 (26.7)	19 (31.7)	26 (43.3)	
[Table/Fig-2]: Comparison of positivity rates of ZN (Ziehl Neelsen), Modified Fite- Faraco and fluorescent stains II - Indeterminate Lenrosy, TT- Tuberculoid Lenrosy					

Faraco and fluorescent stains. IL- Indeterminate Leprosy, TT- Tuberculoid Leprosy, BT- Borderline Tuberculoid Leprosy, BB- Mid Borderline Leprosy, BL- Borderline Leprosy, LL- Lepromatous Leprosy.

Ziehl-Neelsen method correlated well (r=0.89) with Fite-Faraco method at higher BI (>3) but poorly and insignificantly (p=0.81) with lower BI (<3). However, fluorescent method retains good (r=0.73) and statistically significant correlation (p<0.0001) even at low bacillary loads. Thus, fluorescent method is more sensitive in detecting lepra bacilli in cases with low bacillary load (BI<3) [Table/Fig-3]. FL stain showed 100% sensitivity as against ZN which showed only 75% sensitivity compared to FF method [Table/Fig-4].

Among paucibacillary cases, FL showed a higher BI compared to FF in 9 cases, while among multibacillary cases, only 1 additional case had a higher BI compared to FF. No net additional case could be detected by ZN stain compared to FF. ZN stain showed a lesser BI compared to FF among 7 multibacillary cases [Table/Fig-5].

Fite- Faraco		
BI<3 , Pearson's 'r'	BI>3 , Pearson's 'r'	
-0.04	0.89	
p=0.81	p<0.0001	
0.73	0.84	
(p<0.0001)	(p=0.0004)	
	BI<3 , Pearson's 'r' -0.04 p=0.81 0.73	

[Table/Fig-3]: Bacillary Index (BI) correlation among patients with lower BI (BI<3) and higher BI (BI>3) between the three staining types.

Histopathological	Sensitivity		Specificity		PPV		NPV	
diagnosis	ZN Stain	FL Stain	ZN Stain	FL Stain	ZN Stain	FL Stain	ZN Stain	FL Stain
IL	100	100	100	75.86	100	12.5	100	100
TL	-	-	100	100	-	-	100	100
BT	50	100	100	100	100	100	83.33	100
BB	-	-	-	-	-	-	-	-
BL	50	100	-	-	100	100	0	-
LL	100	100	-	-	100	100	-	-
Mean	75	100	100	91.95	100	78.125	70.8325	100

[Table/Fig-4]: Histological findings and correlation of modified Fite-faraco stain (FF) with Ziehl-Neelsen (ZN) and fluorescent stain (FL). PPV (Positive Predictive Value), NPV (Negative Predictive Value).

BI	PB Cases	MB Cases	Total		
FL>FF	9	2	11		
FL <ff< td=""><td>0</td><td>1</td><td>1</td></ff<>	0	1	1		
Net additional cases detected by FL	9	1	10		
BI	PB Cases	MB Cases	Total		
ZN>FF	1	0	1		
ZN <ff< td=""><td>1</td><td>7</td><td>8</td></ff<>	1	7	8		
Net additional cases detected by FL	0	-7	-7		
[Table/Fig-5]: Cases showing upgrading of BI by fluorescent stain (FL) compared					

o Ziehl- Neelsen (ZN) and Modified Fite Faraco (FF) among paucibacillary and mult

Use of FL stain resulted in diagnosis of an additional case of multibacillary category while ZN stain failed to correctly classify one case of MB as diagnosed by FF stain [Table/Fig-6].

Overall, both ZN and fluorescent method correlated significantly (p<0.0001 in both and r= 0.96 and 0.98 respectively). However, when we looked at groups with lower BI (<3) and higher BI (>3), fluorescent method retained good (r=0.73) and statistically significant correlation (p<0.0001) with FF method even at low bacillary loads; however ZN method showed poor (r=-0.03) and insignificant correlation with FF method (p=0.81) with lower BI (<3). This is similar to the observation seen with different histopathological types, where fluorescent method retained useful sensitivity even in histopathological types with lower bacillary load [Table/Fig-7].

BI	to	FF Multi to FL Pauci	Net Upgradation of Ridley's Scale		to	Net Upgradation of Ridley's Scale
No. of Cases	1	0	1	1	2	-1

[Table/Fig-6]: Comparison of shift in Ridley's BI scale by Fluorescent (FL) stain and Ziehl Neelsen (ZN) stain with that of Fite Faraco (FF) method among paucibacillary and multibacillary cases.

DISCUSSION

Although being on a path of declining burden globally [4], leprosy continues to be a major public health problem in India with an annual new case detection rate of 0.84 per 10, 000 population [8]. Leprosy affects skin, peripheral nerves and other organs directly or indirectly, leading to progressive and permanent deformities in the patients. Clinical presentations are varied and much diversity exists between the clinical and histopathological features [1].

Timely and accurate diagnosis has a pivotal role to play as far as management of the disease and prevention of complications is concerned. Demonstration of the *Mycobacterium leprae* in the lesional skin biopsies with special stains is the method of diagnosis. For the purpose of treatment those cases with no bacilli were classified as Paucibacillary (PB) while those which showed bacilli as Multibacillary (MB) types. This classification has undergone several modifications [4].

The present study demonstrates that fluorescent staining showed a higher positivity rate in detecting the bacilli in contrast to FF which correlated with the studies done by Nayak AS et al., Bhatia et al., Jariwala et al., and Lacordaire Lopes de Faria [9,12,16,17] [Table/Fig-7].

Also, in the present study, ZN staining showed a lower positivity compared to FL. Bhatia et al., also showed more positives by fluorescent method compared to ZN stain, though they did not use FF in their study [11].

In the study done by Nayak AS et al., difference in rate of positivity between FF and FL stains were higher in tuberculoid leprosy [9], whereas, in our study the difference was higher in indeterminate leprosy. This could be because of fewer TT cases in our study, leading to insufficient sample size for statistical evaluation.

Lacordaire Lopes de Faria and Hardas et al., demonstrated that modified FF produced higher positivity rates than that with fluorescent microscopy [17,18]. In their study, they used egg albumin as adhesive and phenol which is known to produce considerable artifactual staining. However, confounding artifacts were absent in our study as well as in that done by Nayak AS et al., because adhesives were not used [9]. The solid stained bacilli were highlighted due to bright yellow-green fluorescence in contrast to pale yellow color of the artifacts.

Considering Fite-Faraco (FF) method to be the standard test, we compared the performance of ZN and FL stain methods. FL stain

showed 100% sensitivity as against ZN which showed only 75% sensitivity compared to FF method [Table/Fig-4]. The apparent lower specificity of FL may in fact reflect the lower sensitivity of Fite-Faraco method which we considered as gold standard for comparison since we excluded any artifacts and non-solid bacilli as positive in our results.

However, from the present as well as other studies [9-17], it is evident that the positivity rate with FL stain was more compared to modified FF. Furthermore, the higher positivity rates with FL stain were seen in cases with lower bacillary load while the difference leveled out with lepromatous and borderline lepromatous cases (no difference) [Table/Fig-8]. Among paucibacillary cases in particular, FL stain showed a higher BI compared to FF stain. This highlights the superiority of FL, especially in cases with lower bacillary load. Added to this, with FL stain, there was a shift of paucibacillary to additional multibacillary cases in the present study. This can shift a paucibacillary case to multibacillary category, which in turn has implications in therapy, prognosis, possibility of relapse and complications [4]. Hence, FL stain has higher case pickup rate particularly among those with bacillary index less than three as proved by this study. According to Reja et al., positivity with ZN stain was better than that with FF, which was comparable with the present study [6]. The positivity rates with FF stain by Manandhar U et al., and Shivamurthy V et al., were 25% and 23% which was close to that of the present study [19,20].

Various Studies	ZN Stain	Fite-Faraco Procedure	Fluorescence Method		
	No. of Positive Cases	No. of Positive Cases	No. of Positive Cases		
Present study (2016)	26.7% (16/60)	31.7% (19/60)	43.3% (26/60)		
Jariwala et al., [16] (1979)	-	40.0% (20/50)	44.0% (22/50)		
Bhatia et al., [11] (1988)	67.8%(57/84)	-	89.2% (75/84)		
Lacordaire Lopes de Faria [17] (1974)	-	86.6% (26/30)	33.3% (10/30)		
Nayak SV et al., [9] (2003)	-	44.64% (25/56)	69.64% (39/56)		
Manandhar U et al., [21] (2013)	NA	25% (18/72)	NA		
Shivamurthy V et al., [20] (2013)	NA	23% (46/200)	NA		
Reja AHH et al., [6] (2013)	50.9% (84/165)	60% (99/165)	-		
[Table/Fig.7]: Comparison of positivity rates of 7N staining modified Fite-Faraco					

[Table/Fig-7]: Comparison of positivity rates of ZN staining, modified Fite-Faracc and fluorescent stain with that of other studies.

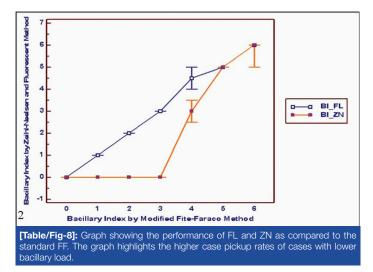

Newer diagnostic modalities like PCR for leprosy are being investigated. Difficult cases of leprosy like pure neuritic and indeterminate types can be detected and disease burden estimated by quantitative PCR [6]. However, for the more common cases, Polymerase Chain Reaction (PCR) runs the risk for being falsely positive and thus overestimating the disease burden. Additionally, PCR is a much costlier higher technology [21]. In the world, as per WHO recent reports [4], leprosy is a public health problem mainly in developing and underdeveloped countries. In these regions, where there are financial and infrastructural constraints, fluorescent based staining methods are difficult to implement, let alone PCR.

LIMITATION

The availability and cost of the fluorescent microscope is probably a limiting factor especially in resource poor setting. However, in areas with high disease burden, this method of diagnosis outweighs the concerns of cost. Very few studies including the current study are available on the effect of staining methods in bacteriological indexing of leprosy. More such studies using larger sample size, with possible effects on inter-observer variability are looked forward to.

CONCLUSION

Fluorescent microscopy can be used as a supplementary tool when tissue sections stained by modified Fite-Faraco method fail to detect the bacilli or categorize as paucibacillary cases. The current study proved the superior sensitivity of the Fluorescent method compared to Fite-Faraco or ZN staining. Additionally, paucibacillary case diagnosed on ZN/Fite-Faraco may be shifted by the fluorescent method to the multibacillary category, thus influencing the treatment and outcome. According to us, fluorescent microscopic technique is worthy diagnostic practice in every leprosy burden areas.

REFERENCES

- [1] Laga AC, Milner DA. Bacterial Diseases. In: Elder DE, Elenitsas R, Rosenbach M, Murphy GE, Rubin AI, Xu X, editors. Lever's Histopathology of Skin. Philadelphia: Wolters Kluwer; 2015. Pp. 663-72.
- Abulafia J, Vignale RA. Leprosy: pathogenesis updated. Int J Dermatol. 1999; [2] 38:321-34.

- [3] Jopling WH, McDougall AC. Definition, epidemiology and World distribution. In: Hand book of Leprosy. 5th ed. New Delhi: CBS publishers and distributors; 2005. Pp. 1-8.
- WHO. Weekly Epidemiological Record, No. 34, 4 September 2015. 461-76. [4]
- Kumaran SM, Bhat IP, Madhukara J, Rout P, Elizabeth J. Comparison of bacillary [5] index on slit skin smear with bacillary index of granuloma in leprosy and its relevance to present therapeutic regimens. Ind J Dermatol. 2015;60(1):51-54.
- [6] Reja AHH, Biswas N, Biswas S, Dasgupta S, Chowdhury IH, Banerjee S, et al. Fite-Faraco staining in combination with multiplex polymerase chain reaction: A new approach to leprosy diagnosis. Indian J Dermatol Venereol Lerp. 2013:79(5):693-700.
- [7] Burdash NM, West ME, Bannister ER, Dyar C, Duncan RC. Evaluation of a dualstaining method for acid-fast bacilli. J Clin Micrbiol. 1975:149-150.
- [8] Park K. Epidemiology of communicable diseases. Park's textbook of preventive & social medicine. 20th ed. Jabalpur (India): M/s Banarasidas Bhanot Publishers; 2009. Pp. 264-78.
- [9] Navak SV, Shivarudrappa AS, Mukkamil AS. Role of fluorescent microscopy in detecting Mycobacterium leprae in tissue sections. Annals Diagn Pathol. 2003;7:78-81.
- [10] A N, Nagarajappa A, Prabhu D. Sensitivity of fluorescent microscopy in detecting Mycobacterium lepre in tissue sections. The Internet Journal of Pathology. 2010:11(2): 01-05.
- [11] Bhatia VN, Cherian E, Harikrishnan S. Auramine staining in detecting small number of bacilli in skin smears. Ind J Lepr. 1988;60(1):13-16.
- [12] Bhatia VN, Rao S, Saraswathi G. Auramine staining in histopathological sections. Ind J Lepr. 1987;59(4):386-89.
- [13] Mansfield RE. An improved method for the fluorochrome staining of mycobacteria in tissues and smears. Am J Clin Pathol. 1970;53:394-406.
- [14] Gohar MA. A note on fluorescence microscopy in the diagnosis of leprosy. J Trop Med Hyg. 1952;55(7):156-57.
- [15] Kuper SWA, May JR. Detection of acid fast organisms in tissue sections by fluorescence microscopy. J Path Bact. 1960;79:59-68.
- [16] Jariwal HJ, Kelkar SS. Fluorescence microscopy for detection of M. Leprae in tissue sections. Int J Lepr. 1979;47(1):33-36.
- [17] Faria LL. Fluorescent staining of mycobacterium leprae in tissue sections comparison with Fite-Faraco procedure. Int J lepr. 1974;42:52-54.
- [18] Hardas U, Lele V. Evaluation of fluorescent microscopy for detection of Mycobacterium leprae. Lepr India. 1981;53(2):273-77.
- [19] Shivamurthy V, Gurubasavaraj H, Shashikala PS, Kumar P. Histomorphological study of leprosy. Afr J Med Health Sci. 2013;12:68-73.
- [20] Manandhar U, Adhikari RC, Sayami G. Clinico-histopathological correlation of skin biopsies in leprosy. J Pathol Nep. 2013;3:452-58.
- [21] Sandhika W, Adriaty D, Agusnic I. Detection of Mycobacterium leprae In formalinfixed paraffin-embedded sample by fite-faraco staining and polymerase chain reaction. Procedia Chemistry. 2016;18:231-36.

PARTICULARS OF CONTRIBUTORS:

- Associate Professor, Department of Pathology, Kasturba Medical College, Mangalore, Karnataka, India.
- 2. Professor, Department of Pathology, Shri BM Patil Medical College, Mangalore, Karnataka, India.
- Consultant Endocrinologist, Department of Endocrinology, Kasturba Medical College & Hospital, Mangalore, Karnataka, India. 3
- Associate Professor, Department of Pathology, Kasturba Medical College, Mangalore, Karnataka, India. 4
- 5.
- Professor, Department of Pathology, Shri BM Patil Medical College, Mangalore, Karnataka, India. Professor, Department of Pathology, Shri BM Patil Medical College, Mangalore, Karnataka, India. 6

NAME, ADDRESS, E-MAIL ID OF THE CORRESPONDING AUTHOR:

Dr. Deepa Sowkur Anandarama Adiga.

Department of Pathology, Kasturba Medical College, Mangalore, Karnataka-575001, India. E-mail: deepa.adiga@gmail.com

FINANCIAL OR OTHER COMPETING INTERESTS: None.

Date of Submission: Jul 14, 2016 Date of Peer Review: Jul 26, 2016 Date of Acceptance: Sep 07, 2016 Date of Publishing: Oct 01, 2016